Original Article

Corresponding Author

Yu Sun https://orcid.org/0000-0002-9263-2640

Department of Orthopedic Surgery, Peking University Third Hospital, Beijing 100191, China Email: sunyuor@vip.sina.com

Co-corresponding Author

Feifei Zhou https://orcid.org/0000-0001-9114-9123

Department of Orthopedic Surgery, Peking University Third Hospital, Beijing 100191, China Email: orthozhou@163.com

Received: June 30, 2022 Revised: August 30, 2022 Accepted: September 11, 2022

*Shuo Cao and Xin Chen contributed equally to this study as co-first authors.



This is an Open Access article distributed under the terms of the Creative Commons Attribution Non-Commercial License (https://creative.commons.org/licenses/by-nc/4.0/) which permits unrestricted non-commercial use, distribution, and reproduction in any medium, provided the original work is properly cited.

Copyright © 2022 by the Korean Spinal Neurosurgery Society

INTRODUCTION

Evaluation and Comparation of a Novel Surgical Technique and Hemivertebra Resection to the Correction of Congenital Cervical Scoliosis in Lower Cervical and Cervicothoracic Spine

Shuo Cao*, Xin Chen*, Shengfa Pan, Yinze Diao, Yanbin Zhao, Tian Xia, Weishi Li, Feifei Zhou, Yu Sun

Department of Orthopaedics, Engineering Research Center of Bone and Joint Precision Medicine, Beijing Key Laboratory of Spinal Disease Research, Peking University Third Hospital, Beijing, China

Objective: To report concave-side distraction technique to treat congenital cervical scoliosis in lower cervical and cervicothoracic spine. To evaluate and compare clinical and radio-graphic results of this procedure with classic hemivertebra resection procedure.

Methods: This study reviewed 29 patients in last 13 years. These patients were divided into convex-side resection group (group R) and concave-side distraction group (group D). Radiographic assessment was based on parameter changes preoperatively, postoperatively and at last follow-up. Demographic data, surgical data and complications were also evaluated and compared between the 2 groups.

Results: In group R, mean age was 8.9 ± 3.3 years and follow-up was 46 ± 18 months. Operation time and blood loss averaged 500 ± 100 minutes, 703 ± 367 mL. In group D, mean age was 9.9 ± 2.8 years and follow-up was 34 ± 14 months. Operation time and blood loss averaged 501 ± 112 minutes, 374 ± 181 mL. Structural Cobb angle was corrected from $29.4^{\circ} \pm 12.5^{\circ}$ to $5.3^{\circ} (2.1^{\circ}-18.1^{\circ})$ (p = 0.001) and $33.7^{\circ} \pm 14.1^{\circ}$ to $12.8^{\circ} \pm 11.4^{\circ}$ (p < 0.001) in groups R and D. Compensatory Cobb angle had a spontaneous correction rate of 59.6% (40.0%-80.8%) and $59.7\% \pm 23.0\%$ in groups R and D. Mandibular incline, clavicle angle and spine coronal balance were significantly improved at last follow-up in both groups. All correction rates were not statistically different between groups. However, group D had significant less blood loss (p < 0.001) and operation time (p = 0.004) per vertebra than group R. Seven patients developed C5 nerve root palsy and recovered by 6 months of follow-up. **Conclusion:** Both surgical procedures are safe and effective in correcting congenital cervical scoliosis. But concave-side distraction technique has less blood loss and time-consuming dur-

ing surgery, which provides a better option for the treatment of congenital cervical scoliosis.

Keywords: Congenital cervical scoliosis, Convex-side resection, Concave-side distraction, Spinal fusion

Congenital cervical scoliosis is caused by multiple defects of segmentation or formation of vertebra, including hemivertebra,

wedged vertebra, butterfly vertebra, block vertebrae, and unilateral bar.¹ Major curve in cervical region usually associates with proximal thoracic compensatory curve.² These deformities usually appear in children and adolescents with undesired appear-



ance, including head tilt, shoulder imbalance and asymmetrical facial development,³ which often trouble their patients and families. Pain or neurologic deficits due to the deformity are rare in the beginning and these symptoms usually occur later secondary to instability and degenerative arthritis in the hypermobile segments adjacent to the anomaly.⁴

Deformed vertebra in cervical region is unusual and the incidence is low compared to that in the thoracic and lumbar regions.⁵ This anomaly is usually associated with additional deformities and the most common is congenital synostosis of 2 or more cervical vertebras, known as Klippel-Feil syndrome.⁶ The potential of compensation in adjacent spine regions is low and conservative treatment, for example brace treatment, is unable to influence the unbalanced spinal growth.7 Because of the complex anatomy of deformed vertebra and adjacent structures, such as nerve roots and vertebral arteries, it greatly increases the difficulty of surgical correction. Thus, surgical treatment was limited to posterior fusion in situ without scoliosis correction for a long time.^{8,9} Until 2005, Ruf et al.⁵ reported a combined approach to resect hemivertebra to correct cervical scoliosis. Currently, hemivertebra resection is a widely accepted surgical technique to correct congenital cervical scoliosis^{5,10-14} and was adopted since 2009 in our department. Since 2016, we developed a novel surgical technique to treat congenital cervical scoliosis. Instead of hemivertebra resection on convex side, we distract and fill the deficiency on concave side, The purpose of this study is (1) to report a novel surgical technique instead of hemivertebra resection and (2) to evaluate and compare the clinical and radiological outcomes between the 2 surgical techniques.

MATERIALS AND METHODS

1. Inclusion and Exclusion Criteria

Inclusion criteria was patients with the presence of torticollis caused by congenital cervical scoliosis (defined as a Cobb angle of $> 10^{\circ}$) in lower cervical and cervicothoracic spine; Operation and follow-up were performed in our hospital. The indication for surgery is patients with severe disfiguring deformity or patients with proven or expected deterioration deformities.

Exclusion criteria included (1) Patients with congenital cervical scoliosis caused by deformed vertebra in cranial-cervical junction or other causes of torticollis appearance, such as muscular torticollis, ocular torticollis, neurogenic torticollis, etc.; (2) Patients with other spinal deformity or disease, such as cervical kyphosis or kyphoscoliosis, congenital deformity of middle and lower thoracic spine, lumbar spine, ankylosing spondylitis, severe ossification of cervical posterior longitudinal ligament, etc.; (3) Cervical infectious diseases, cervical primary, or metastatic tumor; (4) Have a history of spinal trauma or surgery; (5) Imaging data are incomplete or follow-up time less than 24 months.

2. General Data

We reviewed 76 cases from congenital cervical scoliosis database in our department from January 2009 till now. According to inclusion and exclusion criteria, 29 patients were included in this study. According to different surgical procedures, we divided these 29 patients into 2 groups, convex-side resection group (group R), which was performed before 2016, and concave-side distraction group (group D), which was performed after 2016. These 2 surgical procedures had same surgical indication. The details of patients' demographic and operative data were recorded in Tables 1 and 2.

This study protocol was approved by the Medical Science Research Ethics Committee of the Peking University Third Hospital (approval number: 2015269) and written evidence of informed consent was obtained from patients' parents.

3. Radiographic Assessment

Photos and radiographic images were captured on each patient at a relaxed standing position, with no correction of torticollis. Computed tomography (CT) was performed to provide the details of osseous malformation. Computed tomographic angiography (CTA) was used before operation to evaluate for vertebral and carotid artery malformations. Radiographic parameters were measured independently by 2 surgeons before surgery, 3 months after surgery, and at last follow-up. We recorded the average of each measurement.

On coronal reconstruction view of CT scan, we recorded structural Cobb angle, which is the large curve in the segments with vertebral deformities causing clinical asymmetry or head deviation and needs to be surgically corrected. It is shown as the angle between the lines drawn parallel to the superior endplate of the most cranial vertebra and to the inferior endplate of the most caudal vertebra in the curve.

On standing posteroanterior radiographs of the spine, we measured 4 parameters to describe scoliosis: (1) Compensatory Cobb angle, the small curve without vertebral deformities. It is compensatory to the structural curve and is shown as the angle between the lines drawn parallel to the superior endplate of the most cranial vertebra and to the inferior endplate of the most caudal vertebra in the curve; (2) Mandible incline, the angle between horizontal line and the line through mandibular angles

Group	Patient No.	Sex	Age (yr)	Deformity types	VA anomaly	Follow-up period (mo)
R	1	М	5	Left C5 fully segmented HVB; C2-3 right unilateral bar	None	54
	2	F	10	Left T2 fully segmented HVB; C2-3, C5-T1 block vertebra	None	48
	3	F	10	Left C3 semi segmented WVB; C2-3, C6-7 block vertebra	Right twisted VA	72
	4	М	7	Right C6 fully segmented HVB; Occipitalization of atlas; C3-5 block vertebra	Right fine VA	72
	5	F	12	Right T1 fully segmented HVB; C2–4, C5–6 block vertebra	Right fine VA	60
	6	М	6	Left C4 fully segmented HVB	None	24
	7	F	9	Right C3 semi segmented WVB; Occipitalization of atlas; C2-3 block vertebra	Left fine VA	24
	8	М	14	Right C3 semi segmented WVB; C2-4 block vertebra	None	28
	9	F	8	Left C6 fully segmented WVB	None	60
	10	М	12	Right C3 fully segmented WVB	None	72
	11	М	9	Right C4 fully segmented HVB; C2–3 block vertebra; dysplasia of occipital condyle and atlas	None	24
	12	F	7	Left C4 semi segmented WVB; Occipitalization of atlas, Atlantoaxial subluxation; C5–6 right unilateral bar	Left fine VA	6
	13	F	4	Left C4 non segmented butterfly VB; C2-5 block vertebra; C6-7 right unilateral bar	None	48
	14	М	6	Left C3 non segmented HVB; C1-4 block vertebra	None	48
	15	F	15	Left C4 semi segmented HVB; C1-4 block vertebra	None	36
D	1	F	10	Left C3 semi segmented WVB; C3-4 block vertebra	None	24
	2	F	9	Right C5 fully segmented HVB; C2-4 block vertebra	None	31
	3	М	6	Left C3 fully segmented HVB	Left fine VA	30
	4	М	7	Left C3 fully segmented WVB; C2-3 right unilateral bar	None	24
	5	М	10	Left C4 nonsegmented HBV; C2–5 block vertebra	None	24
	6	F	6	Left C3 nonsegmented WBV; C2-3-4 block vertebra	Right fine VA	26
	7	F	6	Right T1 fully segmented HVB; C5–7, T2–3 block vertebra	None	60
	8	М	10	Right C3 semi segmented WVB; C2-3 block vertebra	None	48
	9	F	9	Left C3 semi segmented HVB; C2–3 right unilateral bar	None	25
	10	F	13	Left C3 nonsegmented WBV; C2-6 block vertebra; C2-3 right unilateral bar	Right fine VA	24
	11	М	13	Left C3,C5 non segmented WVB; C2-6 block vertebra	None	72
	12	М	13	Left C5 nonsegmented HVB, C2-3,C4-5-6 block vertebra	None	24
	13	М	14	Right C3 fully segmented HVB, left T2 fully segmented HVB	None	48
	14	М	13	Right C5 fully segmented HVB; C2-4, C6-7 block vertebra; T1 butterfly vertebra	None	24

Group R, convex-side resection group; group D, concave-side distraction group; VA, vertebral artery; HVB, hemivertebra; WVB, wedged vertebra; VB, vertebra.

on both sides; (3) Clavicle angle, the angle between horizontal line and the line through the clavicular distal end on both sides; and (4) Spine coronal balance, the distance between a vertical line drawn from the apex of the odontoid process and the vertical line through the midpoint of superior endplate of sacrum. The details are shown in Fig. 1.

All parameters were obtained from the PACS (picture archiving and communication system) of the hospital, with an accuracy of 0.1 mm or 0.1°. The postoperative correction rate was calculated using [(preoperation parameter–postoperation parameter)/preoperation parameter] × 100%.

4. Surgical Techniques

In our department, convex-side resection and concave-side distraction procedure were used before and after 2016. The details of surgical techniques were introduced as follows.

TUUL	19 Inc	THE OULBEAU ACTURES FOR DEFINITION						
Group	Patient No.	Surgical details	Resected VB or distracted segment	Fusion levels	VB of screw placement	Surgical time (min)	Blood loss (mL)	Complications
Ч	-	A: C5 hemivertebrectomy P: C5 laminectomy; left C4–6 facetectomy; C4, C6 pedicle screw fixation and fusion A: C4–6 bone fusion with plate fixation	C5	C4-6	C4, C6	570	500	None
	2	A: T2 hemivertebrectomy P: T2 laminectomy; left T1–2–3 facetectomy; T1, T3 pedicle screw fixation and fusion A: T1–3bone fusion with plate fixation	T2	T1-3	T1, T3	550	006	None
	б	A: C3 partial wedged vertebrectomy P: C3 laminectomy; left C2–3 facetectomy; C2, C3 pedicle screw fixation and fusion A: C2–3 bone fusion with plate fixation	C3	C2-3	C2, C3	510	006	None
	4	A: C6 hemivertebrectomy P: C6 laminectomy; left C5–6 facetectomy; C5, T1 pedicle screw fixation and fusion A: C5–7 bone fusion with plate fixation	C6	C5-T1	C5, T1	670	600	None
	Ŋ	A: T1 hemivertebrectomy P: T1 laminectomy; left C7–T2 facetectomy; C7, T2 pedicle screw fixation and fusion A:C7–T2 bone fusion with plate fixation	T1	C7-T2	C7, T2	600	750	C5 verve root palsy on convex side
	9	A: C4 hemivertebrectomy P: C4 laminectomy; left C3–5 facetectomy; C3, C5 pedicle screw fixation and fusion A:C3–5 bone fusion with plate fixation	C4	C3-5	C3, C5	358	1,100	None
		A: C3 partial wedged vertebrectomy P: C3 laminectomy; right C2–4 facetectomy; C2, C4 pedicle screw fixation and fusion A: C2–4 bone fusion with plate fixation	C3	C2-4	C2, C4	500	700	None
	×	A: C3 wedged vertebrectomy P: C3 laminectomy; right C2–4 facetectomy; C2, C4 pedicle screw fixation and fusion A:C2–4 bone fusion with plate fixation	C3	C2-4	C2, C4	500	1,500	None
	6	A: C6 partial wedged vertebrectomy P: C6 partial laminectomy; left C5–6 facetectomy; C5, C7 pedicle screw fixation and fusion A: C5–6 bone fusion with plate fixation	C6	C5-7	C5, C7	483	100	None
	10	A: C3 partial wedged vertebrectomy P: Right C2–3 laminectomy and facetectomy; C2, C3 pedicle screw fixation and fusion A: C2–3 bone fusion with plate fixation	C3	C2-3	C2, C3	279	150	None
	11	A: C4 hemivertebrectomy P: C4 laminectomy; right C3–5 facetectomy; C2, C6 pedicle screw fixation and fusion A: C3–5 bone fusion with plate fixation	C4	C2-6	C2, C6	360	700	C5 verve root palsy on convex side
	12	A: C4 partial wedged vertebrectomy P: C4 partial laminectomy; left C3–5 facetectomy; Occipital screws and C3, C5, C7 pedicle screw fixation and fusion A: C3–5 bone fusion with plate fixation	C4	C0-7	C3, C5, C7	572	850	C5 verve root palsy on concave side
	13	A: C4 butterfly vertebrectomy P: C4 laminectomy; left C3–5 facetectomy; C3,C5 pedicle screw fixation and fusion A: C3–5 bone fusion with plate fixation	C4	C3-5	C3, C5	528	400	None
	14	A: C3 hemivertebrectomy P: C3 laminectomy; left C2–4 facetectomy; C2, C4 pedicle screw fixation and fusion A: C2–4 bone fusion with plate fixation	C3	C0-4	C2, C4	494	400	None
	15	A: C4 hemivertebrectomy P: C4 laminectomy; left C3–5 facetectomy; C2, C6 pedicle screw fixation and fusion A: C3–6 bone fusion with plate fixation	C4	C2-6	C2, C6	523	1,000	None
D	1	A: C4–5 discectomy, soft tissue release P: right C4–5 facetectomy and distraction, 3D spacer inserted; C4, C5 pedicle screw fixation and fusion A: C4–5 bone fusion with plate fixation	C4-5	C4-5	C4, C5	326	125	None
								(Continued)

	rauent No.	Surgical details	or distracted segment	Fusion levels	screw placement	time (min)	Blood loss (mL)	Complications
	2 A: i	A: C4–6 discectomy, soft tissue release P: left C4–6 facetectomy and distraction, 3D spacer inserted; C4, C6 pedicle screw fixation and fusion A: C4–6 bone fusion with plate fixation	C4-6	C4-6	C4, C6	402	110	C5 verve root palsy on concave side
	3 A: H	A: C3–4 discectomy, soft tissue release P: C3 laminectomy, C3–4 facetectomy and right C3–4 distraction, cage inserted; C2, C4 pedicle screw fixation and fusion A: C2–4 bone fusion with plate fixation	C3-4	C2-4	C2, C4	424	260	None
	4 A:	A: C3–4 discectomy, soft tissue release P: right C3–4 facetectomy and distraction, cage inserted; C2, C4 pedicle screw fixation and fusion A: C3–4 bone fusion with plate fixation	C3-4	C2-4	C2, C4	394	240	None
	5 A:	A: C5–6 discectomy, soft tissue release P: right C5–6 facetectomy and distraction, cage inserted; C5, C6 pedicle screw fixation and fusion A: C5–6 bone fusion with plate fixation	C5–6	C5-6	C5, C6	603	500	C5 verve root palsy on concave side
-	6 A: s	A: C4–5 discectomy P: right C4–5 facetectomy and distraction, cage inserted; C2, C5 pedicle screw fixation and fusion A: C4–5 bone fusion with plate fixation	C4-5	C2-5	C2, C5	344	115	None
	7 A: f	A: C7–T1 discectomy P: left C7–T2 distraction, cage inserted; C5, C7, T2, T4 pedicle screw fixation and fusion A: C7–T2 bone fusion with plate fixation	C7-T2	C5-T4	C5, C7, T2, T4	514	500	None
	8 A: f	A:C3-4 discectomy P: left C2-4 facetectomy and distraction, cage inserted; C2, C4 pedicle screw fixation and fusion A: C2-4 bone fusion with plate fixation	C2-4	C2-4	C2, C4	447	200	None
	9 A: i	A: C3-4-5 discectomy, soft tissue release P: right C3-4-5 facetectomy and distraction, two cages inserted; C2, C4, C5 pedicle screw fixation and fusion A: C3-4-5 bone fusion with plate fixation	C3-4,C4-5	C2-5	C2, C4, C5	589	430	C5 verve root palsy on convex side
1	10 A:	A: C4-5-6-7 discectomy, soft release P: right C5-6-7 facetectomy and distraction, two cages inserted; C4, C6, C7 pedicle screw fixation and fusion A: C4-5-6-7 bone fusion with plate fixation	C5-6,C6-7	C4-7	C4, C6, C7	660	500	None
1	11 A:	A: Osteotomy among C3-4-5, soft release P: Osteotomy among C3-4-5 lamina, right C2-4, C4-6 distraction, two cages inserted; C2, C4, C6 pedicle screw fixation and fusion A: C2-4-6 bone fusion with plate fixation	C2-4,C4-6	C2-6	C2, C4, C6	604	600	None
1	12 A:	A: C3–4, C6–7 discectomy, soft tissue release P: right C3–4, C6–7 facetectomy and distraction, 2 cages inserted, C3, C4, C6, C7 pedicle screw fixation and fusion A: C3–4, C6–7 bone fusion with plate fixation	C3-4,C6-7	C3-4, C6-7	C3, C4, C6, C7	450	550	None
1	13 A: t l	A: C2–4, T1–3 discectomy, soft tissue release P: left C2–4, right T1–3 facetectomy and distraction, two cages inserted; C2, C4, C7, T1, T3, T4 pedicle screw fixation and fusion A: C2–4, T1–3 bone fusion with plate fixation	C2-4,T1-3	C2-4, C7-T4	C2, C4, C7, T1, T3, T4	652	510	None
1	14 A: 6	A: C4–5–6, C7–T1 discectomy P: left C4–6, C7–T1 facetectomy and distraction, 2 cages inserted; C2, C4, C6, C7, T1, T3 pedicle screw fixation and fusion A: C4–6, C7–T1 bone fusion with plate fixation	C4-6, C7- T1	C2-T3	C2, C4, C6, C7, T1, T3	606	600	C5 verve root palsy on convex side

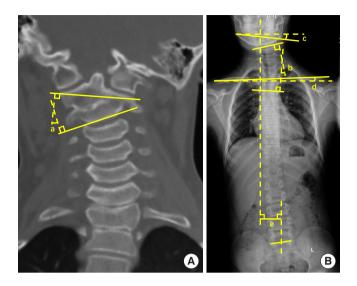

Fig. 1. Radiographic assessment parameters. (A) On the coronal reconstruction view of computed tomography scan, structural Cobb angle (a) is the large curve with vertebral deformities and is shown as the angle between the lines drawn parallel to the superior endplate of the most cranial vertebra and to the inferior endplate of the most caudal vertebra in the curve. (B) On the standing posteroanterior radiographs of the spine, Compensatory Cobb angle (b) is the small curve without vertebral deformities and is compensatory to the structural curve; Mandible incline (c) is the angle between the horizontal line and the line through the mandibular angles on both sides; Clavicle angle (d) is the angle between the horizontal line and the line through the clavicular distal end on both sides; Spine coronal balance (e) is the distance between a vertical line drawn from the apex of the odontoid process and the vertical line through the midpoint of superior endplate of sacrum.

1) Preoperative preparation

A sterilized 3-dimensional (3D)-printed model was prepared to assist the surgeon to make preoperative surgical plan and recognize anatomical malformations during operation. Neurophysiological monitoring of the spinal cord was done throughout the procedure by measuring somatosensory evoked and motorevoked potentials.

2) Convex-side resection technique

Resection of the cervical hemivertebra was performed using an anterior-posterior-anterior combined approach (Fig. 2). Detailed surgical procedures were shown in previous report.¹⁵

The main procedures consist of 3 steps. Step 1: The hemivertebra body and adjacent discs were entirely dissected and the anterior part of transverse process was removed through an anterior approach. The vertebral artery and nerve root were exposed and protected. Step 2: The lamina, lateral mass with pedicle and the posterior part of the transverse process were removed through a posterior approach. The spinal cord, vertebral artery and nerve root were exposed. Pedicle screws and rods were placed and the gap between adjacent levels after resection was closed by bending the head to convex side under Mayfield traction. Step 3: A polyetheretherketone (PEEK) cage contained auto bone graft was placed into the intervertebral space and titanium plate was placed.

3) Concave-side distraction technique

Distraction and lateral opening on concave side to correct cervical scoliosis was also performed using an anterior-posterior-anterior combined approach (Figs. 3, 4).

Step 1: Patient was placed in supine position and then given general anesthesia. Conventional anterior cervical approach was used to reach prevertebral space. According to preoperative plan, the intervertebral discs and cartilage plate were removed by curettage and nucleus pulposus forceps. Musculi longus cervicis was dissected subperiosteally and released to the lateral side of uncovertebral joint. The upper or lower level disc was excised and the epiphyseal plates of the upper and lower segments were scraped off to the lateral side of uncovertebral joint. Posterior longitudinal ligament was released and drainage was placed and the incision was closed temporarily.

Step 2: Patient was then placed in the prone position. The lamina, lateral masses on both sides and facet joints were exposed. Pedicle screws were placed in the adjacent upper and lower segments under navigational guidance and fixation rods were placed. After pedicle screws were distracted on concave side under simultaneous Mayfield traction, a valley gap between facet joint on concave side was created. The cartilage of the facet joint was completely removed and cortical bone was roughened. According to the degree of distraction, a well-reshaped and polished PEEK cage or a 3D-printed customized titanium alloy spacer was placed between the upper and lower facet joints and make sure it was in close contact with the cortical bone of the facet joints. After satisfactory position was confirmed under fluoroscopy, nail rod system was locked. Allograft bone grafting was performed around cage, on facet joint, lateral mass, and lamina. Drainage was placed and the incision was closed.

Step 3: Then the patient was placed in supine position for anterior fusion with plate fixation. The upper and lower cartilage plates of the adjacent vertebral bodies were completely removed and the cortical bone was roughened. A PEEK cage or a 3Dprinted customized titanium alloy spacer was grafted into the intervertebral space on concave side, above which a titanium

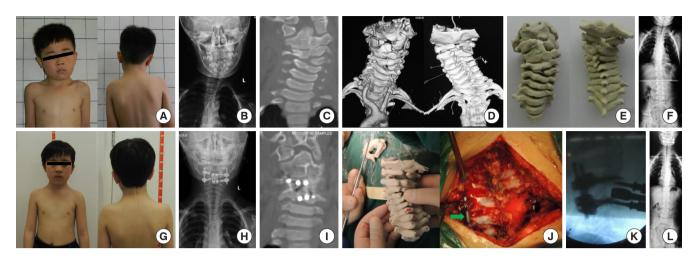

Fig. 2. Photographs and radiographs from case 6, group R (convex-side resection group). A 6-year-old boy with left C4 fully segmented hemivertebra. (A) A preoperative photograph shows obvious torticollis and head tilt. (B, C, F) Posteroanterior radiographs and computed tomography (CT) scan on coronal reconstruction view show mandible incline angle is 6.1°, clavicle angle is 1.3° and spine coronal balance is 18.0 mm. Structural and compensatory Cobb angle are 31.6°, 25.4°. (D, E) Three-dimensional (3D) reconstruction on CT scan and 3D-printed model. (G) Photographs after surgery show obvious improved appearance. (H, I, L) Posteroanterior radiographs and CT scan show mandible incline angle is 0.4°, clavicle angle is 1.4° and spine coronal balance is 25.2 mm. Structural and compensatory Cobb angle are 7.7°, 14.7°. (J, K) Photographs show a sterilized 3D printed model is prepared to assist the surgeon in recognizing anatomical malformations during operation. A gap is showed after left C4 hemi lamina resection (green arrow) and intraoperative fluoroscopy.

plate was placed. At last drainage was placed and the incision was closed.

4) Postoperative management

After surgery, patients were given sufficient analgesia (intravenous nonsteroidal anti-inflammatory drugs and analgesic drugs combined with weak opioids) and prevention of infection (cephalosporin, intravenous infusion for 48 hours). When the drainage flow was less than 50 mL/24 hours, the drainage tube was removed. After the anterior and posterior drainage tubes were removed, the patient was able to move to the ground. Postoperative neck brace braking was not required but within 6 weeks after operation, collar protection should be applied when going out for activities.

5. Statistical Analysis

An adaptation of Shapiro-Wilk test was used to examine whether the data were normally distributed. Continuous variables with normal distribution were presents as mean±standard deviation; nonnormal variables were reported as median (interquartile range). Categorical variables were analyzed by chi-square test. Mean of 2 continuous normally distributed variables between the 2 groups were compared by 2-independent samples t-test; nonnormal variables were assessed with the Mann-Whitney U-test. Mean of 2 continuous normally distributed variables before and after operation were compared by paired sample ttest in each group; nonnormal variables were assessed with Wilcoxon sign rank test. The data were analysed by IBM SPSS Statistics ver. 20.0 (IBM Co., Armonk, NY, USA). A p-value of < 0.05 was considered significant.

RESULTS

1. Demographic and Operative Data in Each Group

No patient presented neurologic deficit before surgery in these 2 groups. Convex-side resection group (group R) contained 15 patients (7 males and 8 females) with an average age of 8.9 ± 3.3 years (range, 4–15 years) at surgery. All cases in group R were resected one hemivertebra or wedged vertebra totally or partially. The mean operation time was 500 ± 100 minutes (range, 279–670 minutes) with an average blood loss of 703 ± 367 mL (range, 100–1,500 mL). The mean follow-up was 46 ± 18 months (range, 24–72 months) (Table 1). Concave-side distraction group (group D) contained 14 patients (8 males and 6 females) with an average age of 9.9 ± 2.8 years (range, 6–14 years) at surgery. Eight patients were distracted in 1 segment and 6 were distracted in 2 segments. The mean operation time was 501 ± 112 minutes (range, 326–660 minutes) with an average blood loss of

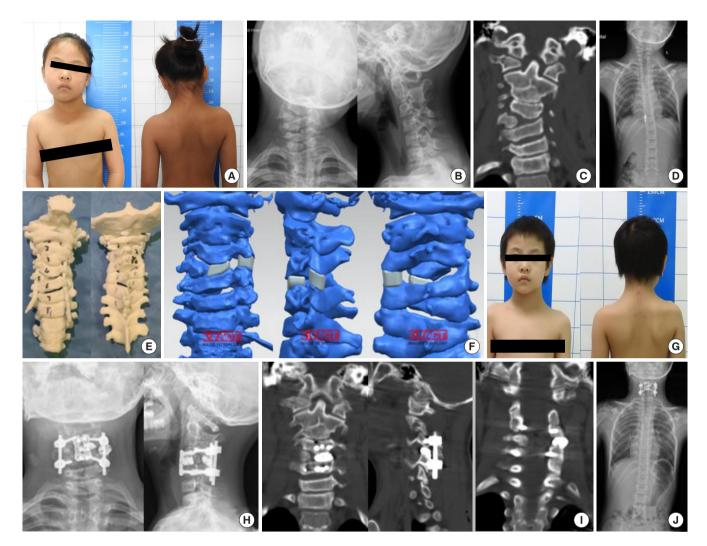

Fig. 3. Photographs and radiographs from case 2, group D (concave-side distraction group). A 9-year-old girl with right C5 fully segmented hemivertebra and C2–3 block vertebra. (A) A preoperative photograph shows obvious torticollis and head tilt. (B–D) Posteroanterior radiographs and computed tomography (CT) scan on coronal reconstruction view show mandible incline angle is 6.3°, clavicle angle is 2.1°, spine coronal balance is 15.3 mm. Structural and compensatory Cobb angle are 35.4°, 11.0°. (D, E) Three-dimensional (3D) printed model and designed surgical plan show C5 right hemivertebra and 3D-printed metal spacers are placed between left C4–6 vertebral bodies and left C4–6 facet joint to distract concave side. (G) Photographs after surgery show obvious improved appearance. (H, I, J) Posteroanterior radiographs and CT scan show mandible incline angle is 0.1°, clavicle angle is 5.2°, spine coronal balance is 7.2 mm. Structural and compensatory Cobb angle are 4.9°, 1.7°. Two 3D-printed metal spacers between left C4–6 vertebral bodies and left C4–6 facet joint are placed as surgical plan.

 374 ± 181 mL (range, 110–600 mL). The mean follow-up was 34 ± 14 months (range, 24–60 months) (Table 1).

Because of the different number of surgical segments in 2 groups, total operation time and total blood loss during surgery cannot make good comparison between groups. Except for the procedure of resection and distraction, pedicle screw placement is the most influential procedure for intraoperative bleeding and operation time. Thus, these 2 data were divided by the number of pedicle screw placed vertebra in each patient. The verte-

bra of screw placement was shown in Table 2. Therefore, we obtained 2 new indicators to describe operation time and intraoperative blood loss. Operation time per vertebra was 243 ± 51 minutes (range, 140-335 minutes) and 181 ± 55 minutes (range, 101-302 minutes) in groups R and D, respectively. Blood loss per vertebra was 342 ± 183 mL (range, 50-750 mL) and 123 ± 55 mL (range, 55-250 mL) in groups R and D, respectively.

= 0.074

= 0.057

LFU)

0.325

= 0.378

= 0.551

0.630

0.427

= 0.858 = 0.080 = 0.559

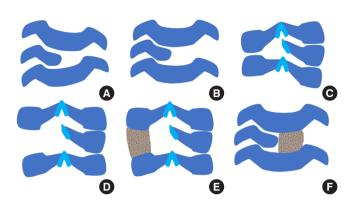

Fig. 4. Diagram of each surgical process for concave-side distraction technique. (A) Anterior approach, the initial status before surgery. (B) Soft tissue release on intervertebral disc and uncovertebral joint. (C) Posterior approach, the initial status before surgery. (D) Soft tissue release on facet joint capsule and ligamentum flavum. (E) Place a 3-dimensional (3D)printed customized spacer between the facet joint on concave side to correct scoliosis. (F) Anterior approach, place a 3Dprinted customized spacer between the vertebral bodies on concave side to correct scoliosis.

2. Correction Results in Each Group

In group R, the mean structural Cobb angle was $29.4^{\circ} \pm 12.5^{\circ}$ before surgery and 5.3° (range, $2.1^{\circ}-18.1^{\circ}$) after surgery (Z = -3.408, p = 0.001) with an average correction rate of 81.7% (range, 38.0%-90.3%) and 4.2° (range, 1.5°-14.6°) at the last follow-up (Z = -2.544, p = 0.057). The distal compensatory curve averaged $19.3^{\circ} \pm 11.6^{\circ}$ before surgery and $8.7^{\circ} \pm 6.8^{\circ}$ after surgery (t = 4.129, p = 0.001) with a mean spontaneous correction rate of 59.6% (range, 40.0%–80.8%) and it was $7.7^{\circ} \pm 6.3^{\circ}$ at the last follow-up (t=1.019, p=0.325). In terms of head tilt and shoulder balance, mandibular incline was corrected from $7.4^{\circ} \pm 5.1^{\circ}$ to 2.5° (range, $2.1^{\circ}-4.3^{\circ}$) (Z = -2.386, p = 0.017) and clavicle angle was corrected from $4.8^{\circ} \pm 3.2^{\circ}$ to 1.1° (range, $0.5^{\circ}-2.3^{\circ}$) (Z = -1.875, p = 0.035). Spine Coronal balance changed from 30.3 mm (range, 18.0-46.4 mm) to 10.0 mm (range, 6.7-29.0 mm) (Z = -2.101, p = 0.036).

In group D, the mean structural Cobb angle was $33.7^{\circ} \pm 14.1^{\circ}$ before surgery and $12.8^{\circ} \pm 11.4^{\circ}$ after surgery (t = 11.197, p < 0.001) with an average correction rate of $66.7\% \pm 23.4\%$ and $12.5^{\circ} \pm 11.0^{\circ}$ at the last follow-up (t = 0.493, p = 0.630). The distal compensatory curve averaged $19.9^{\circ} \pm 8.6^{\circ}$ before surgery and $8.9^{\circ} \pm 7.7^{\circ}$ after surgery (t = 8.473, p < 0.001) with a mean spontaneous correction rate of $59.7\% \pm 23.0\%$ and it was $8.7^{\circ} \pm 7.1^{\circ}$ at the last follow-up (t = 0.819, p = 0.427). In terms of head tilt and shoulder balance, mandibular incline was corrected from $4.5^{\circ} \pm 2.6^{\circ}$ to 1.6° (range, $0.3^{\circ}-4.4^{\circ}$) (Z = -2.543, p = 0.011) and clavicle angle was corrected from $4.0^{\circ} \pm 2.0^{\circ}$ to $2.0^{\circ} \pm 1.7^{\circ}$ (t = 3.140, p = 0.008).

	0 1	Т						
Group	parameter	Preoperation	Postoperation	Correction rate after operation (%)	p-value (preop vs. postop)	LFU	Correction rate at LFU (%)	p-value (postop vs. L
Ч	Structural Cobb angle (°)	29.4 ± 12.5	5.3 (2.1,18.1)	81.7 (38.0–90.3)	$Z = -3.408, p = 0.001^{*}$	4.2(1.5-14.6)	81.7 (46.7–92.2)	Z=-2.544, p=
	Compensatory Cobb angle (°)	19.3 ± 11.6	8.7 ± 6.8	59.6(40.0 - 80.8)	$t = 4.129, p = 0.001^{*}$	7.7 ± 6.3	70.0 (36.9-89.9)	t = 1.019, p = 0
	Mandibular incline (°)	7.4 ± 5.1	2.5 (2.1-4.3)	53.7 (20.7–77.0)	$Z = -2.386, p = 0.017^{*}$	2.2 ± 1.7	77.8 (49.2–90.0)	Z=-1.789, p=
	Clavicle angle (°)	4.8 ± 3.2	1.1(0.5-2.3)	56.2 (5.7–88.9)	$Z = -1.875$, $p = 0.035^*$ 1.5 (0.5–2.3)	1.5(0.5-2.3)	65.7 (16.2–71.2)	Z=-0.881, p=
	Spine coronal balance (mm)	30.3(18.0-46.4)	$10.0 \ (6.7 - 29.0)$	52.2 (-5.3-77.6)	$Z = -2.101, p = 0.036^{*}$	12.4 (5.4–22.3)	67.2 (0.0–78.8)	Z=-0.596, p=
D	Structural Cobb angle (°)	33.7 ± 14.1	12.8 ± 11.4	66.7 ± 23.4	$t = 11.197, p < 0.001^*$	12.5 ± 11.0	67.7 ± 23.0	t = 0.493, p = 0
	Compensatory Cobb angle (°)	19.9 ± 8.6	8.9 ± 7.7	59.7 ± 23.0	$t = 8.437$, $p < 0.001^*$	8.3 ± 7.1	63.7 ± 20.8	t = 0.819, p = 0.819
	Mandibular incline (°)	4.5 ± 2.6	1.6(0.3-4.4)	44.2 ± 48.1	$Z = -2.543, p = 0.011^{*}$	2.5 ± 1.8	55.3 (6.2-82.9)	Z=0.183, p=
	Clavicle angle (°)	4.0 ± 2.0	2.0 ± 1.7	40.0 (23.6-85.9)	$t = 3.140, p = 0.008^{*}$	1.3 ± 1.2	73.7 (44.3–94.4)	t=-1.749, p=
	Spine coronal balance (mm)	25.9 ± 15.4	8.5 (6.3–22.1)	28.7 ± 57.7	$Z =3.006, p = 0.010^{*}$ 7.1 (4.6–17.8)	7.1 (4.6–17.8)	61.1 (15.1-82.8)	Z=0.600, p=
Values	Values are presented as mean±standard deviation or median (interquartile range).	deviation or medi	an (interquartile ra	inge).				

https://doi.org/10.14245/ns.2244554.277

Group R, convex-side resection group; group D, concave-side distraction group; LFU, last follow-up.

*p<0.05.

Variable	Group R (15 cases)	Group D (14 cases)	p-value
Sex, male:female	7:8	8:6	$X^2 = 0.318, p = 0.715$
Age (yr)	8.9 ± 3.3	9.9 ± 2.8	t = -0.863, P = 0.396
Operation time per vertebra (min)	243 ± 51	181 ± 55	$t = 3.146, p = 0.004^*$
Blood loss per vertebra (mL)	342 ± 183	123 ± 55	$t = 4.408, p < 0.001^*$
Complication cases	3/15	4/14	$X^2 = 0.291, p = 0.682$
Correction rate at LFU (%)			
Structural Cobb angle (°)	81.7 (46.7–92.2)	67.7 ± 23.0	Z = -0.415, p = 0.683
Compensatory Cobb angle (°)	70.0 (36.9-89.9)	63.7 ± 20.8	Z = -0.153, p = 0.879
Mandibular incline (°)	77.8 (49.2–90.0)	55.3 (6.2-82.9)	Z = -1.616, p = 0.106
Clavicle angle (°)	65.7 (16.2–71.2)	73.7 (44.3–94.4)	Z = -1.223, p = 0.234
Spine coronal balance (mm)	67.2 (0.0-78.8)	61.1 (15.1-82.8)	Z = -0.284, p = 0.777

Table 4. Comparison between the 2 groups

Values are presented as mean ± standard deviation or median (interquartile range).

Group R, convex-side resection group; group D, concave-side distraction group; LFU, last follow-up. *p<0.05.

Spine Coronal balance changed from 25.9 ± 15.4 mm to 8.5 mm (range, 6.3–22.1 mm) (Z=-3.006, p=0.010). Details were shown in Table 3.

3. Comparasion Between Groups

In demographic and operative data, group D had less operation time per vertebra (t=3.146, p=0.004) and less blood loss per vertebra (t=4.408, p<0.001) than group R. The other data showed no statistical difference between the 2 groups. Meanwhile, there was no statistical difference in correction rate of each radiological parameter between the 2 groups (Table 4).

4. Complications

In group R, 3 of 15 patients developed a postoperative C5 nerve root palsy with a decrease in deltoid muscle strength. Two cases had palsy on convex side and the other one had it on concave side. In group D, 4 of 14 patients developed a postoperative C5 nerve root palsy. Two cases had palsy on convex side and the other 2 had it on concave side (Table 1). All patients were treated with conservative treatment and their symptoms were completely recovered by 6 months after the surgery. No vertebral artery injuries, dural sac tear, reoperation caused by pedicle screw malpositioning or other severe complications were observed either during surgery or the follow-up period. The bone fusion (infiltration of trabeculae in the bone grafting) was achieved in all patients at last follow-up.

DISCUSSION

Congenital cervical scoliosis is a rare but severe spinal deformity. It usually detected incidentally and radiographs are taken only when the patients develop decompensated head and neck tilt that proves recalcitrant to physical therapy.¹⁶ The prognosis depends on the type of the deformity. Patients with fully segmented hemivertebrae bode a poor prognosis, especially in combination with contralateral bar formation.¹⁷ Therefore, the main reason for medical consultations in our department was aesthetic asymmetries noticed by the patients'parents. The parents were concerned because exposure to undesired comments from children's peers about their appearance could lead to the development of psychosocial problems.

There is little possibility for compensation above the deformity region in cervical spine.⁵ In addition, congenital cervical scoliosis is usually associated with other deformities such as Klippel-Feil syndrome,¹⁸ which further reduce the number of flexible segments and the possibility for compensation in cervical spine. The result is an increasing tilt of head and neck. Patients with head tilt tend to have a horizontal binocular gaze and will develop compensatory curves in the cervicothoracic junction. If the flexibility of the upper thoracic spine is reduced due to additional congenital anomalies, the attempt to horizontalize gaze may produce trunk shift to the side of the cervical convexity and lead to shoulder imbalance.

Surgical treatment should be considered in patients with severe disfiguring deformity or poor prognosis. Posterior arthrodesis *in situ* of the affected part in spine^{9,19,20} is commonly recom-

mended surgical technique in last century. However, this maneuver has no effect on correcting existing scoliosis and a long period of immobilization is necessary to achieve a solid fusion. Thus, the resection of the hemivertebra seems a logical surgical technique. In thoracic and lumbar spine, a comparatively less invasive posterior approach is sufficient for resection hemivertebra.²¹ However, the anatomic situation of cervical spine is complicated by the course of the vertebral arteries. Thus, to complete resect the hemivertebra requires a combined anterior and posterior approach with meticulous protection of the spinal cord, the nerve roots, and the vertebral arteries during surgery. After complete resection of the hemivertebra, the correction is achieved by closing the gap with anterior and posterior compression instrumentation. The first case of cervical hemivertebra resection with a combined approach was reported in 1981 by Deburge and Briard.²² However, serial reports have been rare since then except for the one by Ruf et al.⁵ in 2005. We started using this surgical technique to treat our first patient in 2009 and reported our 5-year follow-up in 2019.15

Although this technique can obtain satifatory clinical outcome,¹⁵ it still has its disadvantages. Because of the presence of vertebral arteries, the procedure of cervical hemivertebra resection is not only difficult and risky, but also time and labor consuming. The operation is a great challenge to the skill, physical strength and energy of the surgical team. Meanwhile, hemivertebra resection and compression on convex side may lead to iatrogenic foraminal stenosis and increase the incidence of nerve root palsy at the corresponding segment after surgery. The shortening of the convex side may further aggravate the patient's existing short neck deformity, which is not conducive to the recovery of patient's appearance. Therefore, we developed a new surgical technique to avoid hemivertebra resection in 2016, which is concave-side distraction technique. This technique extends the concave side through intervertebral space where the concave apex locates or adjacent intervertebral space to achieve the purpose of scoliosis correction. The avoidance of hemivertebra resection and exposure of vertebral artery and nerve root significantly reduces the difficulty and risk of the operation. This procedure tries to make up for the patient's congenital anatomical deficiency and lengthen the concave side. Although there is no need to expose vertebral artery, preoperative CTA should be performed routinely to determine whether there is abnormality in vertebral artery and whether it will interfere with the distraction on concave side and the placement of prosthesis and pedicle screws.

The principle of convex-side resection technique is to remove

the hemivertebra or the triangle portion of unsegmented vertebrae. We named this procedure as "peak-cut" procedure because it can rebulit the parallel position of upper and lower vertebrae and correct the torticollis. The concave-side distraction technique can be named as "Valley-fill" procedure. Because this procedure creates a gap like a valley between 2 facets and fill this valley with a spacer, it easily rebulits the paralle position of upper and lower vertebrae and correct the torticollis. To perform a "Valley-fill" procedure, we do not need to expose the neurovascular structure. All the process are carried out within the intervertebral space like disc and facet. Therefore it is easier, safer and faster than "peak-cut" procedure. One additional benifit that patient will obtain from this precedure is his/her body height will be taller immdiately after the surgery.

As shown in Table 3, there are significant differences in each group's parameters before and after operation, which means patients' head tilt posture and shoulder imbalance are greatly ameliorated by surgery. Operation can also affect whole spine coronal balance as the parameter of trunk shift reduced significantly after surgery. Meanwhile, there are no significant differences between post operation and at last follow-up in each group's parameters, which indicates these 2 surgical procedures have a stable effect and it's especially important for adolescents. The results above show that each surgical technique is effective and stable to correct congenital cervical scoliosis.

Correction rates of all radiological parameters between the 2 groups have no statistical difference, which indicate these 2 methods have similar orthopedic effect (Table 4). Although 2 surgical techniques have same surgical indications, group D has less operation time per vertebra and less blood loss per vertebrathan group R, which is the result of avoiding hemivertebra resection. Less blood loss and operation time means safer operation and faster postoperative recovery, especially for kids.

Regarding complications, all patients with postoperative C5 nerve root palsy completely recovered by 6 months of followup. Hence we believe that intraoperative traction or transient ischemia of the nerve root could be the main cause for this complication.

Our study has some limitations. First, it had a small sample size and included only certain types of deformities and thus was not fully representative of the complexity of congenital cervical scoliosis since this condition is extremely rare. However, to the best of our knowledge, this is the first study to introduce a novel technique to treat congenital cervical scoliosis. Second, given the young age of our patients, the follow-up duration is still relatively short. Thus, a longterm follow-up study should be conducted in the future. Third, additional clinical results, like patients and parents satisfaction degree, are needed to better evaluate these 2 surgical techniques in the further studies.

CONCLUSION

By means of these 2 surgical techniques, a sufficient correction of cervical scoliotic deformity is achieved and the head tilt is corrected. Concave-side distraction technique has less operation time and blood loss during surgery and similar correction rates compared to hemivertebra resection precedure. It is a better and safer option to treat congenital cervical scoliosis.

NOTES

Conflict of Interest: The authors have nothing to disclose. **Funding:** Application Research and Promotion of Clinical Characteristics in Beijing (Z161100000516004).

Author Contribution: Conceptualization: XC, SP, YD, YZ, TX, WL, FZ, YS; Data curation: SC, YD, TX, WL, YS; Formal analysis: SC, XC, TX, WL, YS; Funding acquisition: XC, SP, YD, YZ, WL, FZ, YS; Methodology: SC, XC, YD, TX, WL, FZ, YS; Project administration: SC, XC, SP, YD, YZ, TX, FZ, YS; Visualization: SC, XC, SP, YZ, WL, FZ, YS; Writing - original draft: SC; Writing - review & editing: SC, YS

ORCID

Shuo Cao: 0000-0003-4026-1881 Xin Chen: 0000-0002-4177-5158 Shengfa Pan: 0000-0003-3214-3666 Yinze Diao: 0000-0003-3250-9445 Yanbin Zhao: 0000-0002-4112-6780 Tian Xia: 0000-0003-2285-5280 Weishi Li: 0000-0001-9512-5436 Feifei Zhou: 0000-0001-9114-9123 Yu Sun: 0000-0002-9263-2640

REFERENCES

- 1. Johal J, Loukas M, Fisahn C, et al. Hemivertebrae: a comprehensive review of embryology, imaging, classification, and management. Childs Nerv Syst 2016;32:2105-9.
- Guille JT, Miller A, Bowen JR, et al. The natural history of Klippel-Feil syndrome: clinical, roentgenographic, and magnetic resonance imaging findings at adulthood. J Pediatr Orthop 1995;15:617-26.

- Chung KR, Kim SH, Choo H, et al. Distalization of the mandibular dentition with mini-implants to correct a Class III malocclusion with a midline deviation. Am J Orthod Dentofacial Orthop 2010;137:135-46.
- Pizzutillo PD, Woods M, Nicholson L, et al. Risk factors in Klippel-Feil syndrome. Spine (Phila Pa 1976) 1994;19:2110-6.
- 5. Ruf M, Jensen R, Harms J. Hemivertebra resection in the cervical spine. Spine (Phila Pa 1976) 2005;30:380-5.
- 6. Frikha R. Klippel-Feil syndrome: a review of the literature. Clin Dysmorphol 2020;29:35-7.
- Karimi MT, Rabczuk T. Scoliosis conservative treatment: a review of literature. J Craniovertebr Junction Spine 2018;9:3-8.
- Winter RB, Moe JH, Lonstein JE. Posterior spinal arthrodesis for congenital scoliosis. An analysis of the cases of two hundred and ninety patients, five to nineteen years old. J Bone Joint Surg Am 1984;66:1188-97.
- Liew SM, Simmons ED Jr. Cervical deformity: rationale for selecting the appropriate fusion technique (anterior, posterior, and 360 degree). Orthop Clin North Am 1998;29:779-86.
- Ruf M, Welk T, Merk HR, et al. Resection of a hemivertebra within the craniocervical junction. Spine (Phila Pa 1976) 2015;40:E1191-4.
- Zhuang Q, Zhang J, Wang S, et al. Multiple cervical hemivertebra resection and staged thoracic pedicle subtraction osteotomy in the treatment of complicated congenital scoliosis. Eur Spine J 2016;25 Suppl 1:188-93.
- 12. Otero-Lopez R, Rivero-Garvia M, Marquez-Rivas J, et al. Cervical subluxation associated with posterior cervical hemivertebra. Childs Nerv Syst 2016;32:387-90.
- 13. Wang S, Li J, Lu G, et al. Cervical hemivertebra resection and torticollis correction: report on two cases and literature review. Eur Spine J 2018;27:501-9.
- Chen Z, Qiu Y, Zhu Z, et al. Posterior-only hemivertebra resection for congenital cervicothoracic scoliosis: correcting neck tilt and balancing the shoulders. Spine (Phila Pa 1976) 2018;43:394-401.
- 15. Yu M, Diao Y, Sun Y, et al. Evaluation of a combined approach to the correction of congenital cervical or cervicothoracic scoliosis. Spine J 2019;19:803-15.
- Canale ST, Griffin DW, Hubbard CN. Congenital muscular torticollis. A long-term follow-up. J Bone Joint Surg Am 1982;64:810-6.
- Marks DS, Qaimkhani SA. The natural history of congenital scoliosis and kyphosis. Spine (Phila Pa 1976) 2009;34:1751-5.
- 18. Xue X, Shen J, Zhang J, et al. Klippel-Feil syndrome in congenital scoliosis. Spine (Phila Pa 1976) 2014;39:E1353-8.

- Dubousset J. Torticollis in children caused by congenital anomalies of the atlas. J Bone Joint Surg Am 1986;68:178-88.
- 20. Winter RB, Moe JH. The results of spinal arthrodesis for congenital spinal deformity in patients younger than five years old. J Bone Joint Surg Am 1982;64:419-32.
- 21. Ruf M, Harms J. Posterior hemivertebra resection with transpedicular instrumentation: early correction in children aged 1 to 6 years. Spine (Phila Pa 1976) 2003;28:2132-8.
- 22. Deburge A, Briard JL. Cervical hemivertebra excision. J Bone Joint Surg Am 1981;63:1335-9.