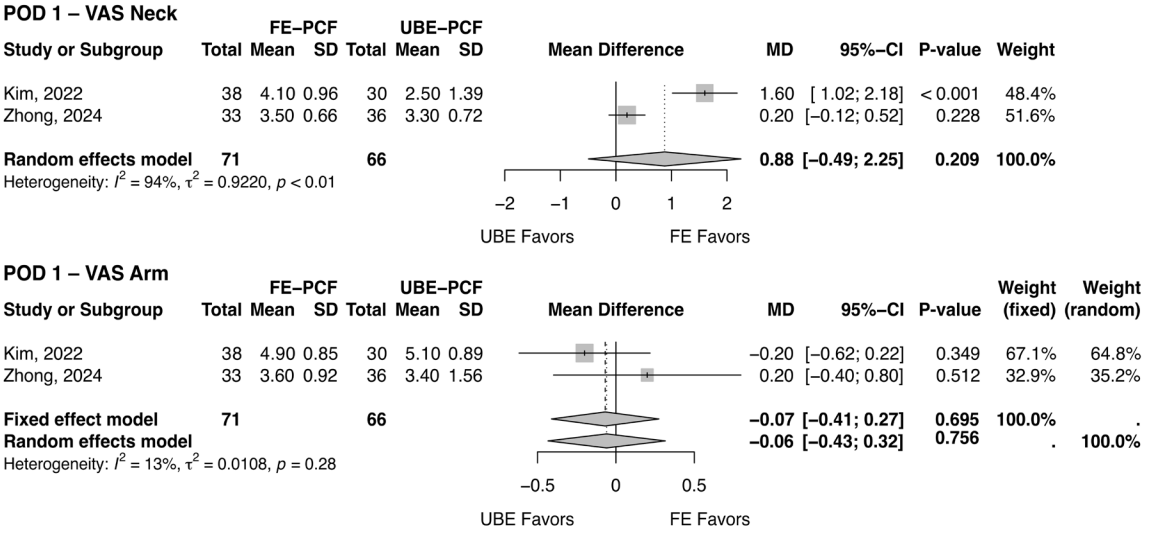

Supplementary Fig. 2. Forest plots for the clinical outcomes of the UBE-PCF and FE-PCF at postoperative 1 day. Mean differences of VAS neck, and VAS arm were not significantly different between the UBE-PCF and FE-PCF ($p > 0.05$). UBE, unilateral biportal endoscopic; FE, full-endoscopic; PCF, posterior cervical foraminotomy; MD, mean difference; SD, standard deviation; CI, confidence interval; POD, postoperative day; VAS, visual analogue scale.

https://doi.org/10.14245/ns.2448430.215